Peter Rabbit  
part 2

10/6/16



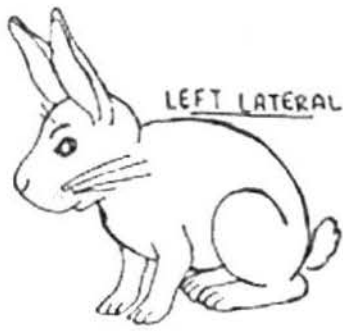

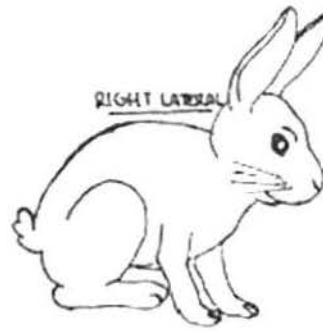

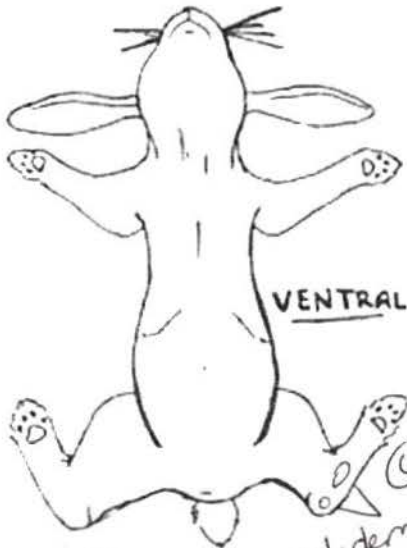

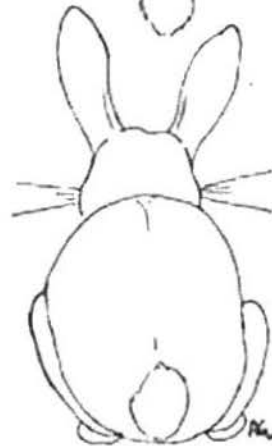

Jarrell, Leslie

Peter

**From:** Jarrell, Leslie  
**Sent:** Wednesday, September 28, 2016 1:52 PM  
**To:** [REDACTED]  
**Cc:** [REDACTED] Graff, Jaimie  
**Subject:** RE: Peter rabbit- clipping some fur

Thanks! Sorry replied to wrong email a minute ago. Will let you know how it goes!  
thanks

**From:** [REDACTED]  
**Sent:** Wednesday, September 28, 2016 1:51 PM  
[REDACTED]  
[REDACTED] Graff, Jaimie <Graff.Jaimie@epa.gov>  
**Subject:** RE: Peter rabbit- clipping some fur

Sounds good, He has been looking more like Johnny Depp on the Pirates of the Caribbean!!!

**From:** Jarrell, Leslie  
**Sent:** Wednesday, September 28, 2016 11:54 AM  
[REDACTED]  
[REDACTED] Graff, Jaimie <Graff.Jaimie@epa.gov>  
**Subject:** Peter rabbit- clipping some fur

Hi [REDACTED]  
Peter rabbit's weight has been steady, and he has been eating well. However he is not the best at grooming. [REDACTED] and I tried to clip some mats today. He is very clean on the "top" and has some fur he can't groom well on belly/ tail. I recommend that [REDACTED] and I clip him with our clippers. Would that be OK? He has some areas on his abdomen and around his legs and even under his neck/ dewlap that I'd like to address. I don't think he will need any isoflurane anesthesia, but potentially--- we may.

Please let us know what you think?  
Thanks,  
Leslie

Jarrell, Leslie

(pete)

**From:** Jarrell, Leslie  
**Sent:** Wednesday, September 28, 2016 1:50 PM  
**To:** [REDACTED]  
**Cc:** [REDACTED] Graff, Jaimie; [REDACTED]  
**Subject:** RE: Rabbit 30- update

Thanks! Hopefully he will be OK with the clippers. He's had some mats clipped before. I'm not sure about the ones under his chin though. We will see, and not push him.  
Thanks.

**From:** [REDACTED]  
**Sent:** Wednesday, September 28, 2016 1:49 PM  
**To:** Jarrell, Leslie <Jarrell.Leslie@epa.gov>; [REDACTED]  
**Cc:** [REDACTED] Graff, Jaimie <Graff.Jaimie@epa.gov>; [REDACTED]  
**Subject:** RE: Rabbit 30- update

sure

**From:** Jarrell, Leslie  
**Sent:** Wednesday, September 28, 2016 11:58 AM  
[REDACTED]  
[REDACTED] Graff, Jaimie <Graff.Jaimie@epa.gov>; [REDACTED]  
**Subject:** Rabbit 30- update

H [REDACTED]  
Baby Girl, Rabbit 30, is at the lower end of her weight range. [REDACTED] noted that she has been eating well and acting normally for her. [REDACTED] and I examined her today. She is a bright, social and active rabbit. I didn't find any obvious issues on exam, but did not check her teeth. We are increasing hay so that should help with tooth issues, unless she has a tooth root abscess. We can't assess her teeth without radiographs.

We will keep an eye on her, and her weight. I would like to pull blood for CBC/Chem as well, sometime during the next few weeks. Would that be OK?

Thanks,  
Leslie

## Jarrell, Leslie

---

**From:** Jarrell, Leslie  
**Sent:** Wednesday, September 28, 2016 1:52 PM  
**To:** [REDACTED]  
**Cc:** [REDACTED] Graff, Jaimie  
**Subject:** RE: Peter rabbit- clipping some fur

Thanks! Sorry replied to wrong email a minute ago. Will let you know how it goes!  
thanks

**From:** [REDACTED]  
**Sent:** Wednesday, September 28, 2016 1:51 PM  
**To:** Jarrell, Leslie <Jarrell.Leslie@epa.gov>; [REDACTED]  
[REDACTED] Graff, Jaimie <Graff.Jaimie@epa.gov>  
**Subject:** RE: Peter rabbit- clipping some fur

Sounds good, He has been looking more like Johnny Depp on the Pirates of the Caribbean!!!

**From:** Jarrell, Leslie  
**Sent:** Wednesday, September 28, 2016 11:54 AM  
**To:** [REDACTED]  
[REDACTED] Graff, Jaimie <Graff.Jaimie@epa.gov>  
**Subject:** Peter rabbit- clipping some fur

Hi [REDACTED]  
Peter rabbit's weight has been steady, and he has been eating well. However he is not the best at grooming. [REDACTED] and I tried to clip some mats today. He is very clean on the "top" and has some fur he can't groom well on belly/ tail. I recommend that [REDACTED] and I clip him with our clippers. Would that be OK? He has some areas on his abdomen and around his legs and even under his neck/ dewlap that I'd like to address. I don't think he will need any isoflurane anesthesia, but potentially--- we may.

Please let us know what you think?

Thanks,  
Leslie

## Jarrell, Leslie

---

**From:** Jarrell, Leslie  
**Sent:** Wednesday, September 28, 2016 11:54 AM  
**To:** [REDACTED]  
**Cc:** [REDACTED] Graff, Jaimie  
**Subject:** Peter rabbit- clipping some fur

Hi [REDACTED]  
Peter rabbit's weight has been steady, and he has been eating well. However he is not the best at grooming. [REDACTED] and I tried to clip some mats today. He is very clean on the "top" and has some fur he can't groom well on belly/ tail. I recommend that [REDACTED] and I clip him with our clippers. Would that be OK? He has some areas on his abdomen and around his legs and even under his neck/ dewlap that I'd like to address. I don't think he will need any isoflurane anesthesia, but potentially--- we may.

Please let us know what you think?  
Thanks,  
Leslie



Jarrell, Leslie

Peter

From: Jarrell, Leslie  
Sent: Tuesday, July 19, 2016 11:19 AM  
To: [REDACTED]  
Cc: [REDACTED] Graff, Jaimie; [REDACTED]

Subject: RE: Rabbit Exams (6)- part 2

Follow Up Flag: Follow up  
Flag Status: Flagged

[REDACTED] and I examined rabbits on 5/2/16 (Leo, Baby Girl and Leo) and 5/24/16 (Dixie, Oopsie and Daisy). I did not pursue oral exams.

- Rabbit 105 Trixie DOB 5/7/14. Did well for exam. BCS 2.5 on a scale of 1 to 5, where 2.5 is ideal. **Weight 4.86 kg.** Weight in 2015 was 4.68 kg.
- Rabbit 102, Leo, DOB 5/7/14, Did well for exam. BCS 2.5 on scale of 1 to 5, where 2.5 is ideal. **Weight 4.36 kg.** Weight in 2015 was 4.20 kg.
- Rabbit 30, Baby Girl, DOB 2/24/08. Did very well for exam. **Weight 4.18 kg.** Monitor.
  - Weight 2/1/13= 4.46 kg
  - Weight 3/25/15= 4.1 kg
  - So she has not lost weight since last year. However, will need to keep an eye on her.
- Rabbit 106, Dixie, DOB 5/7/14. Did well for exam. **Weight 4.04 kg.** Weight last year was 3.94 kg.
- Rabbit 107, Oopsie, Male intact rabbit, DOB 9/2/15, **Weight 3.84 kg.** Did well for exam. Slight mats on hind feet, watch for issues.
- Rabbit 108, Daisy, Female intact rabbit, DOB 9/2/15. **Weight 3.30 kg.** Very nervous, unable to get thorough exam due to temperament. Continue with socialization.

I would like to post the rabbits' weight history in the suite or room. [REDACTED] has made a chart.

Thanks,  
Leslie

From: Jarrell, Leslie  
Sent: Friday, March 25, 2016 12:44 PM

[REDACTED]  
[REDACTED] Graff, Jaimie <Graff.Jaimie@epa.gov>

Subject: Rabbit Exams (4) and UV light - part 1

[REDACTED] and I examined 4 of the rabbits on 3/9/16. The rabbits did pretty well with exams, but I wasn't able to do oral exams on them. Hopefully the younger ones will eventually tolerate it. I will follow up with the other 6 rabbits' exams over the next month.

As a caveat- although dental exams using otoscope are useful at finding gross pathology of the teeth, current standards for dental care in rabbits involve use of skull x-rays. Earlier dental changes can be found on x-rays than by visual exam, and intervention can be started to delay clinical consequences due to pain and weight loss.

- Rabbit #24 Thumper DOB 2/25/08. Did well for exam. BCS 1.75 on a scale of 1 to 5, where 2.5 is ideal. This is a little lower than last year. [REDACTED] increased the pellets for Thumper last year, but Thumper is at 3.42 kg. He was

around 3.44 kg last year this time. However at least he has not lost any significant weight. I would like to see if we can get his body condition up a little. This makes me concerned about his teeth. He is 8 years old.

- Rabbit #25 Peter DOB 2/25/08. Did well with exam but didn't attempt to examine teeth. He had a number of mats which we have started to clip. I am thinking that he may not be able to groom as well as previously. Peter's weight was 3.96 kg. About a year ago, he was at 4.38 kg. This is significant weight loss. His body condition score is around 1.75 out of 5, where 2.5 is ideal and 1 is emaciated. His is 8 years old now.
  - We have access to CBC/ Chemistry panels for evaluating how his kidneys/ liver etc are doing, which I may like to pursue this year if that is OK with you. Most likely, I would think his teeth are an issue, but we don't have radiographs to evaluate him.
  - We will need to keep a close eye on his weight this year. Also keep working on his coat.
- Rabbit #101 Tex. DOB 5/17/14. Did well with exam. Had some mats, which we were able to clip. I'm not sure why he isn't grooming as well as expected. Plan to work on getting him to tolerate oral exam. And possibly more clipping. Weight 4.46 kg, around 1 year ago was 4.14 kg. Good weight.
- Rabbit #104 Jasper- DOB 5/17/14. Very nervous. Still did not tolerate exam very well. Feet well furred. Weight 4.68 kg, around 1 year ago was 4.14 kg. Good weight. Work on tolerating more handling.

Note; Last year I emailed about research on vitamin D in rabbits. This is the abstract from 2014 off PUBMED. Lab rabbits in particular don't get UV light exposure, and these rabbits are older than most NZW are usually kept. I would like to look into possibilities for checking their vitamin D levels over time, and potentially getting some kind of full spectrum lighting. Low levels of vitamin D have had implications in rabbits for; bone issues such as arthritis, and also dental issues. We have seen some level of these issues in a number of rabbits.

Thanks,  
Leslie

Am J Vet Res. 2014 Apr;75(4):380-4. doi: 10.2460/ajvr.75.4.380.

## **Effects of ultraviolet radiation produced from artificial lights on serum 25-hydroxyvitamin D concentration in captive domestic rabbits (*Oryctolagus cuniculi*).**

Emerson JA<sup>1</sup>, Whittington JK, Allender MC, Mitchell MA.

### **Author information**

- <sup>1</sup>Department of Veterinary Clinical Sciences, College of Veterinary Medicine, University of Illinois, Urbana, IL 61802.

### **Abstract**

#### **OBJECTIVE:**

To determine the effects of UVB radiation produced by artificial lights on serum 25-hydroxyvitamin D concentrations in domestic rabbits (*Oryctolagus cuniculi*).

#### **ANIMALS:**



9 juvenile domestic rabbits.

## **PROCEDURES:**

After an acclimation period, rabbits were anesthetized with isoflurane, and an initial blood sample was collected for determination of serum 25-hydroxyvitamin D concentration. Rabbits were randomly assigned to receive 12-hour exposure to UVB radiation produced by 2 compact fluorescent lights daily ( $n = 5$ ) or no UVB supplementation (4) commencing on day 1. The UVB radiation emitted into the cage was measured at 9 points approximately 34 cm from the surface of the UVB light sources (representing the position of the rabbits in the cage) after 10 hours of exposure on days 1, 8, and 14. On day 14, another blood sample was collected from anesthetized rabbits for determination of serum 25-hydroxyvitamin D concentration.

## **RESULTS:**

The UVB radiation level was 8.3 to 58.1  $\mu\text{W}/\text{cm}^2$  for the exposed rabbits and consistently  $< 0.001 \mu\text{W}/\text{cm}^2$  for the control rabbits. Mean  $\pm$  SD serum 25-hydroxyvitamin D concentrations in the rabbits that were or were not provided supplemental UVB radiation for 14 days differed significantly ( $66.4 \pm 14.3 \text{ nmol/L}$  and  $31.7 \pm 9.9 \text{ nmol/L}$ , respectively).

## **CONCLUSIONS AND CLINICAL RELEVANCE:**

Exposure to UVB radiation produced by artificial light significantly increased serum 25-hydroxyvitamin D concentration in juvenile rabbits. Because vitamin D is an essential hormone in vertebrates, these findings suggested that the provision of supplemental UVB radiation to captive rabbits may be important.

## Jarrell, Leslie

---

**From:** Jarrell, Leslie  
**Sent:** Friday, March 25, 2016 12:44 PM  
**To:** [REDACTED]  
**Cc:** [REDACTED] Braff, Jaimie  
**Subject:** Rabbit Exams (4) and UV light - part 1

[REDACTED] and I examined 4 of the rabbits on 3/9/16. The rabbits did pretty well with exams, but I wasn't able to do oral exams on them. Hopefully the younger ones will eventually tolerate it. I will follow up with the other 6 rabbits' exams over the next month.

As a caveat- although dental exams using otoscope are useful at finding gross pathology of the teeth, current standards for dental care in rabbits involve use of skull x-rays. Earlier dental changes can be found on x-rays than by visual exam, and intervention can be started to delay clinical consequences due to pain and weight loss.

- Rabbit #24 Thumper DOB 2/25/08. Did well for exam. BCS 1.75 on a scale of 1 to 5, where 2.5 is ideal. This is a little lower than last year. [REDACTED] increased the pellets for Thumper last year, but Thumper is at 3.42 kg. He was around 3.44 kg last year this time. However at least he has not lost any significant weight. I would like to see if we can get his body condition up a little. This makes me concerned about his teeth. He is 8 years old.
- Rabbit #25 Peter DOB 2/25/08. Did well with exam but didn't attempt to examine teeth. He had a number of mats which we have started to clip. I am thinking that he may not be able to groom as well as previously. Peter's weight was 3.96 kg. About a year ago, he was at 4.38 kg. This is significant weight loss. His body condition score is around 1.75 out of 5, where 2.5 is ideal and 1 is emaciated. His is 8 years old now.
  - We have access to CBC/ Chemistry panels for evaluating how his kidneys/ liver etc are doing, which I may like to pursue this year if that is OK with you. Most likely, I would think his teeth are an issue, but we don't have radiographs to evaluate him.
  - We will need to keep a close eye on his weight this year. Also keep working on his coat.
- Rabbit #101 Tex. DOB 5/17/14. Did well with exam. Had some mats, which we were able to clip. I'm not sure why he isn't grooming as well as expected. Plan to work on getting him to tolerate oral exam. And possibly more clipping. Weight 4.46 kg, around 1 year ago was 4.14 kg. Good weight.
- Rabbit #104 Jasper- DOB 5/17/14. Very nervous. Still did not tolerate exam very well. Feet well furred. Weight 4.68 kg, around 1 year ago was 4.14 kg. Good weight. Work on tolerating more handling.

Note; Last year I emailed about research on vitamin D in rabbits. This is the abstract from 2014 off PUBMED. Lab rabbits in particular don't get UV light exposure, and these rabbits are older than most NZW are usually kept. I would like to look into possibilities for checking their vitamin D levels over time, and potentially getting some kind of full spectrum lighting. Low levels of vitamin D have had implications in rabbits for; bone issues such as arthritis, and also dental issues. We have seen some level of these issues in a number of rabbits.

Thanks,  
Leslie

# Effects of ultraviolet radiation produced from artificial lights on serum 25-hydroxyvitamin D concentration in captive domestic rabbits (*Oryctolagus cuniculi*).

[Emerson JA](#)<sup>1</sup>, [Whittington JK](#), [Allender MC](#), [Mitchell MA](#).

## Author information

- <sup>1</sup>Department of Veterinary Clinical Sciences, College of Veterinary Medicine, University of Illinois, Urbana, IL 61802.

## Abstract

### OBJECTIVE:

To determine the effects of UVB radiation produced by artificial lights on serum 25-hydroxyvitamin D concentrations in domestic rabbits (*Oryctolagus cuniculi*).

### ANIMALS:

9 juvenile domestic rabbits.

### PROCEDURES:

After an acclimation period, rabbits were anesthetized with isoflurane, and an initial blood sample was collected for determination of serum 25-hydroxyvitamin D concentration. Rabbits were randomly assigned to receive 12-hour exposure to UVB radiation produced by 2 compact fluorescent lights daily (n = 5) or no UVB supplementation (4) commencing on day 1. The UVB radiation emitted into the cage was measured at 9 points approximately 34 cm from the surface of the UVB light sources (representing the position of the rabbits in the cage) after 10 hours of exposure on days 1, 8, and 14. On day 14, another blood sample was collected from anesthetized rabbits for determination of serum 25-hydroxyvitamin D concentration.

### RESULTS:

The UVB radiation level was 8.3 to 58.1  $\mu\text{W}/\text{cm}^2$  for the exposed rabbits and consistently  $< 0.001 \mu\text{W}/\text{cm}^2$  for the control rabbits. Mean  $\pm$  SD serum 25-hydroxyvitamin D concentrations in the rabbits that were or were not provided supplemental UVB radiation for 14 days differed significantly ( $66.4 \pm 14.3 \text{ nmol/L}$  and  $31.7 \pm 9.9 \text{ nmol/L}$ , respectively).

### CONCLUSIONS AND CLINICAL RELEVANCE:

Exposure to UVB radiation produced by artificial light significantly increased serum 25-hydroxyvitamin D concentration in juvenile rabbits. Because vitamin D is an essential hormone in vertebrates, these findings suggested that the provision of supplemental UVB radiation to captive rabbits may be important.



# SMALL MAMMAL PATIENT EXAMINATION REPORT CARD

1. Coat/Fur & Skin  
Appears normal Dull/Dry  
Scaly Scabs  
Infection Shedding  
Matted Tumors  
Itchy Hair Loss

2. Eyes  
Appears Normal Discharge  
Inflamed Infection  
Eyelid Deformities Ulcer: L R  
Cataract: L R

3. Ears  
Appears Normal Inflamed: L R  
Dirty Mites  
Tumor: L R Infected  
Excessive Hair Painful

4. Nose  
Appears Normal Nasal Discharge  
Other

5. Mouth, Teeth, Gums **NE**  
Appears Normal Broken Teeth  
Tartar Buildup Tumors  
Overgrown Incisors Inflamed Lips  
Overgrown Molars Periodontal Disease  
Overgrown roots Abscessed

6. Legs & Paws  
Appears Normal Joint Problems  
Swollen Lameness  
Other

7. Heart **200/gallop**  
Appears Normal Fast  
Slow Irregular  
Murmur

8. Lungs  
Appears Normal Coughing  
Abnormal Sound Congestion  
Rapid Respiration Dyspnea

9. Abdomen  
Appears Normal Abnormal Mass  
Enlarged Organs Tense/Painful  
Fluid Swollen

10. Gastrointestinal System  
Appears Normal Abnormal Feces  
Stasis/Impaction Parasites  
Anorexia

11. Urogenital System  
Appears Normal Abnormal Urination  
Mammary Tumors Genital Discharge  
Abnormal Testicles

12. Weight  
Normal Obese **Bcs**  
Heavy By: Thin **~ 1.75**

**TESTS NEEDED:**  
Annual Blood Work  
Urinalysis  
Fecal Examination  
Spay / Neuter  
Microchip  
Skin Scraping  
Fungal Culture  
Ear Cytology

**RECOMMENDATIONS:**  
Cage Change:  
Bedding Change: Change Type  
Diet Change: Please see handout

Tech Initials: \_\_\_\_\_  
Temp: \_\_\_\_\_  
Weight: 3.96 kg

**Appetite:** normal / increased / decreased  
**Water Intake:** normal / increased / decreased  
**Coughing:** No / Yes, Frequency: \_\_\_\_\_  
**Sneezing:** No / Yes, Frequency: \_\_\_\_\_  
**Urination:** normal / increased / decreased  
**Attitude:** normal / abnormal  
**Feces:** normal / abnormal

Presented For: \_\_\_\_\_

Historical Issues/ Medications: \_\_\_\_\_

Current Diet: \_\_\_\_\_

Examination: **Mat's**  
**thin**  
**old**  
**HR gallops 200**  
**RR snuffle**

**WT = 3.96 kg**  
**~ 1 yr ago was 4.38 kg**

**↑ wt loss. unable to v teeth**  
**\* watch carefully \***

Doctor: **Jamell** Doctor's name, DVM Need: \_\_\_\_\_ In: \_\_\_\_\_ Days

DIAGNOSIS OR PROBLEMS

PROGNOSIS

DIFFERENTIAL DIAGNOSIS

PLAN

**Thin.**  
**Grooming**

**Watch**

**unable to get dental**  
**exam dlt temperament**

**monitor**

Today's Date: **3/8/16**  
Pet's Name: **Pete**

Chart #: \_\_\_\_\_  
Last Name: \_\_\_\_\_

Species/ Breed: **Rabbit NZW**

DOB: \_\_\_\_\_  
Color: **white** Sex: **MI**

**#25**

Jarrell, Leslie

Pete

**From:** Jarrell, Leslie  
**Sent:** Thursday, February 25, 2016 2:08 PM  
**To:** [REDACTED]  
**Cc:** [REDACTED] Graff, Jaimie  
**Subject:** RE: Rabbit exams

Thank you!  
Leslie

**From:** [REDACTED]  
**Sent:** Thursday, February 25, 2016 2:08 PM  
**To:** Jarrell, Leslie <Jarrell.Leslie@epa.gov>; [REDACTED]  
**Cc:** [REDACTED] Graff, Jaimie <Graff.Jaimie@epa.gov>  
**Subject:** RE: Rabbit exams

That's fine

**From:** Jarrell, Leslie  
**Sent:** Thursday, February 25, 2016 2:07 PM  
**To:** [REDACTED]  
**Cc:** [REDACTED] Graff, Jaimie <Graff.Jaimie@epa.gov>  
**Subject:** Rabbit exams

Hi [REDACTED]  
It's that time of year for rabbit exams. I've tentatively scheduled March 8 at 1- 2 pm, and March 9 from 9:30- 10:30 AM, and March 16 from 9:30- 10:30 AM for their annual exams. Would that work ok for your schedules?

Thanks,  
Leslie



